MD NILOPHER

22/08/2022 10:35:36

30 Years

Female

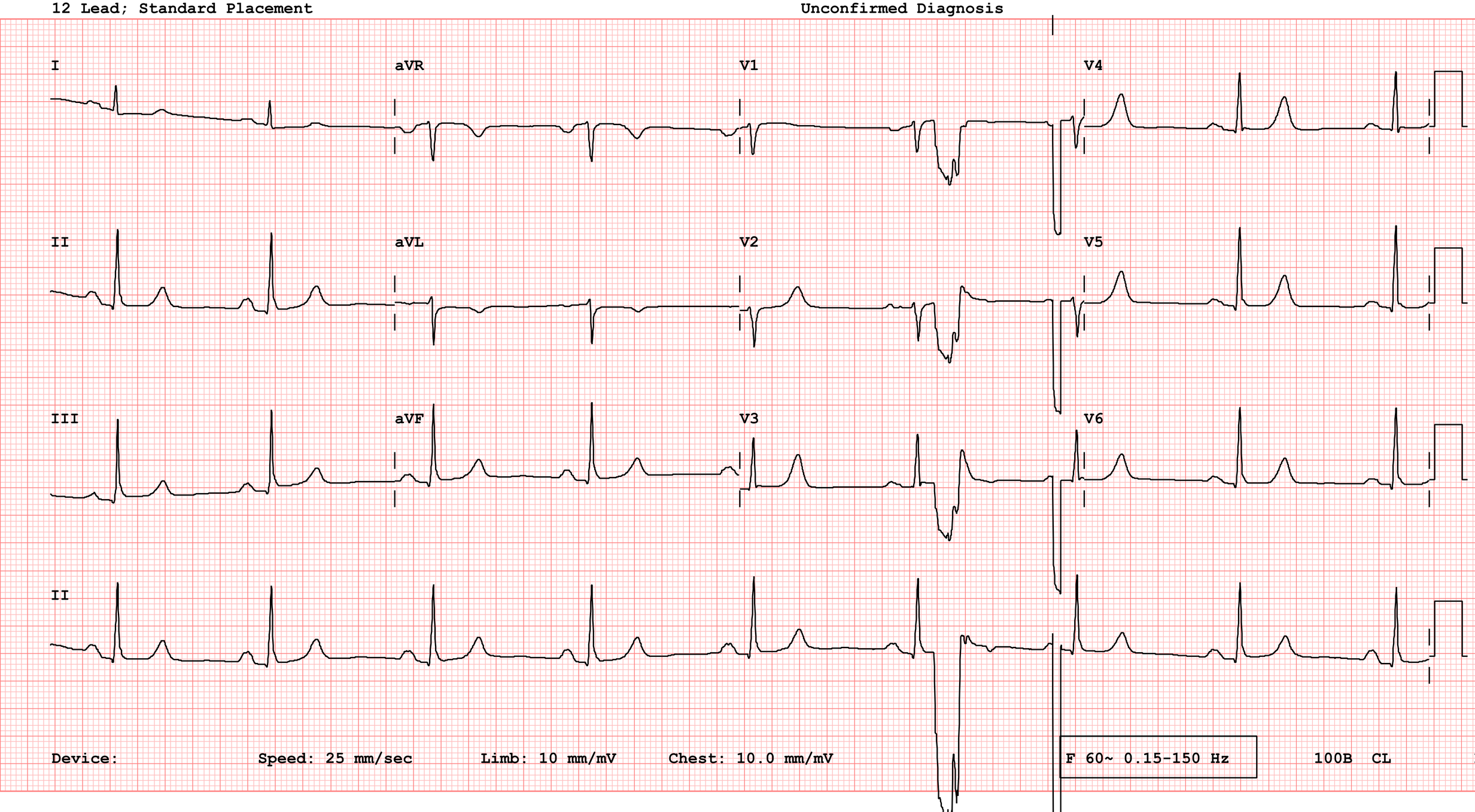
SRINIVASA HEART CENTRE,HNK,WGL.

Rate	52	. SINUS RHYTHM	normal P axis, V-rate 50- 99
RR	1154	. VENTRICULAR PREMATURE COMPLEX	V complex w/ short R-R interval
PR	198	. ST ELEV, PROBABLE NORMAL EARLY REPOL PATTERN	ST elevation, age<55
QRSD	96	. BASELINE WANDER IN LEAD(S) I	
QT	471		
QTcB	438		
QTcF	449		
--AXIS--			
P	63		
QRS	78		
T	81		

- OTHERWISE NORMAL ECG -

12 Lead; Standard Placement

Unconfirmed Diagnosis



Device:

Speed: 25 mm/sec

Limb: 10 mm/mV

Chest: 10.0 mm/mV

F 60~ 0.15-150 Hz

100B CL

P?